

Macroglossia Secondary to Primary Amyloidosis of the Tongue

Hemanth Vamanshankar, Arun B Nair, Marjorie Correa, Ravi C Nayar

ABSTRACT

Introduction: Amyloidosis is a disease entity characterized by the presence of proteinaceous material deposited extracellularly at various locations in the body and in the head and neck region.

Materials and methods: We present a case of macroglossia secondary to amyloidosis of the tongue in a 65-year-old male. He presented with gradually progressive diffuse enlargement of the tongue, difficulty in speech and progressive difficulty in breathing while sleeping. Patient was managed conservatively with steroids and alkylating agents.

Discussion: The most common sites of involvement in systemic amyloidosis are the tongue (63%) and the larynx (19%). Although lingual involvement is common, macroglossia as a presenting symptom, though pathognomonic is rare (5%). Amyloidosis of the tongue typically results in macroglossia, manifested by increased tongue volume, tongue protrusion beyond the alveolar ridge, speech impairment, drooling and dysphagia.

Conclusion: Amyloidosis of the tongue is almost always secondary to systemic disease. An extensive workup is required to differentiate between systemic and localized amyloidosis. The effect of treatment is difficult to estimate, and further research needs to be focused on this aspect. These obstacles can make the diagnosis and management of these lesions particularly challenging.

Keywords: Amyloidosis, Macroglossia, Tongue.

Source of support: Nil

Conflict of interest: None declared

INTRODUCTION

Amyloidosis is a disease entity characterized by the presence of proteinaceous material deposited extracellularly at various locations in the body. The incidence of all forms of amyloidosis is about 8 per million persons per year.¹ It may either be systemic or localized.

The systemic variety may be primary, secondary and hereditary or amyloid associated with multiple myeloma. In the head and neck region, the most common sites of involvement in systemic amyloidosis are the tongue (63%) and the larynx (19%).² Although lingual involvement is common, macroglossia as a presenting symptom, though pathognomonic is rare (5%).³

We present a case of macroglossia, secondary to amyloidosis of the tongue with review of relevant literature.

CASE REPORT

A 65 years old male, presented to the otolaryngology outpatient department at St John's Medical College and Hospital, a tertiary care center, Bangalore, South India. He complained of a swelling in the neck, below the right jaw since 7 months. He noticed blebs over the tongue 3 months ago which burst to form ulcers after a week (Fig. 1).

There was a gradually progressive diffuse enlargement of the tongue since 1 month which was associated with speech difficulty. There was history of weight loss since 2 months, and progressive sleep apnea since 1 month. He was diagnosed as having pulmonary tuberculosis 10 years ago, for which he took antitubercular medications for a year.

General physical examination revealed pallor and bilateral pitting type of ankle edema. Head and neck examination confirmed a right submandibular swelling and diffuse thickening of the entire tongue. The submandibular swelling was firm in consistency, separate from the thickened tongue. Skin over the submandibular swelling was normal. A soft, yellowish cystic swelling of 3 × 2 cm was noted on the left lateral border of the tongue.

Laboratory investigations (Table 1) revealed anemia (10.2), with raised total counts (12,000/cu mm) and erythrocyte sedimentation rate (53 mm/hr). Urine microscopy showed proteinuria (2+) with decreased total proteins (4.2) on liver function test. His renal parameters were normal. Sputum acid fast bacilli were negative. Chest X-ray showed multiple well defined calcific nodules seen in both lungs with no evidence of fibrosis or cavity.



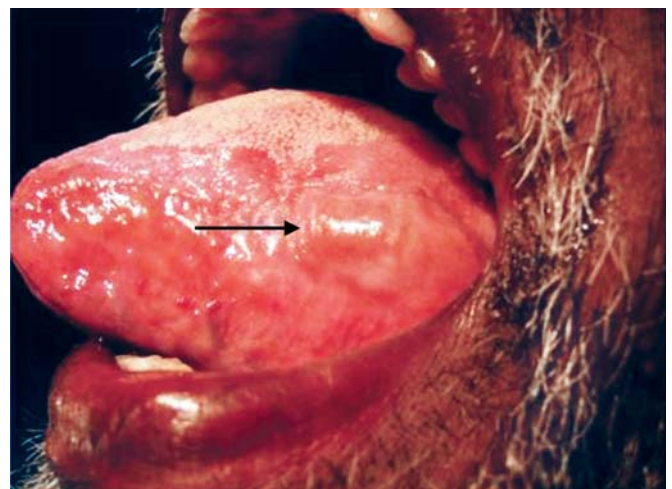

Fig. 1: Cystic lesion in the left lateral border of the tongue

Table 1: Laboratory reports of patient

Test	Patient's report	Lab reference range
Hemoglobin	10.2	Male: 13-18 gm/dl Female: 12-16 gm/dl
Total count	12.000	4,000-10,000 cm/mm
ESR	53	Male: 0-9 mm/hr Female: 10-20 mm/hr
Total protein	4.2	6-8 gm/dl
Blood urea	26	10-50 mg/dl
Serum creatinine	0.8	0.6-1.1 mg/dl
T3	0.65	0.87-1.78 ng/ml
T4	6.62	6.09-12.23 mcg/dl
TSH	3.36	0.34-4.1 μ /ml
Sputum AFB	Negative	Negative
Urine microbiology	2+	Nil

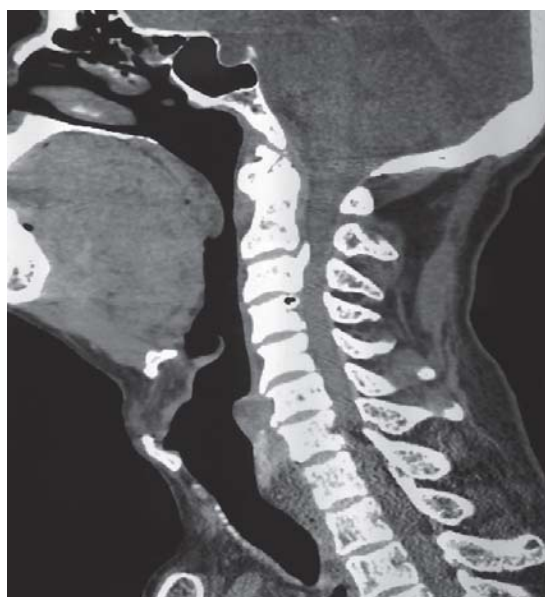

**Fig. 2:** CT scan showing symmetrical enlargement of the tongue with lytic lesions in the vertebral bodies

Computed tomographic scan confirmed the significant symmetrical enlargement of the tongue. There were also lytic lesions in the vertebral bodies (Fig. 2).

The differential diagnoses considered were multiple myeloma, histiocytosis and hyperparathyroidism. Bence-Jones proteins in urine were negative. Serum protein electrophoresis revealed hypoalbuminemia with decrease in gamma globulins. Levels of T3, T4, TSH in blood were within normal ranges (T3: 0.65, T4: 6.62, TSH: 3.36). Bone scan was also normal. Echocardiogram showed a mild tricuspid regurgitation, pulmonary artery hypertension, sclerosed aortic valve and a left ventricular diastolic dysfunction. Antinuclear antibodies were negative. Hence, a provisional diagnosis of amyloidosis was considered. The patient underwent a biopsy of the tongue lesion under local anesthesia to confirm the same.

Histopathology of the cystic lesion of the tongue on hematoxylin and eosin (H&E) stain showed a fibromuscular

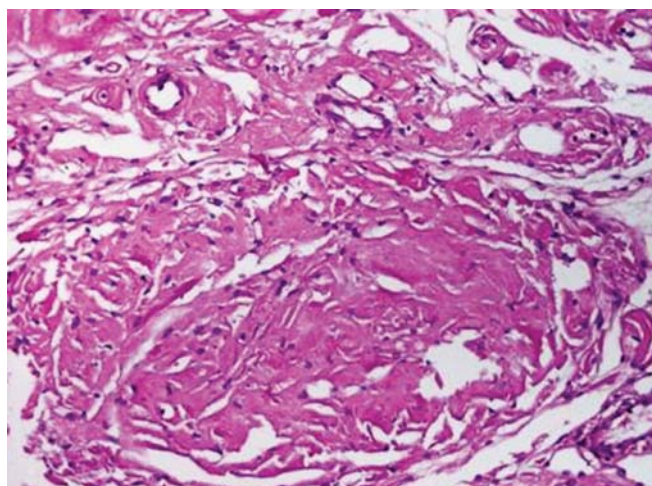

**Fig. 3:** Amyloid showing glossy eosinophilic staining on H&E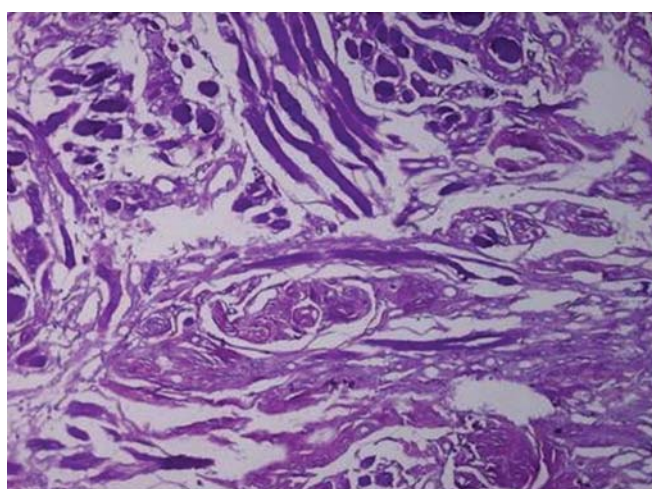 **Fig. 4:** Metachromatic staining wherein the blue colored crystal violet stains amyloid magenta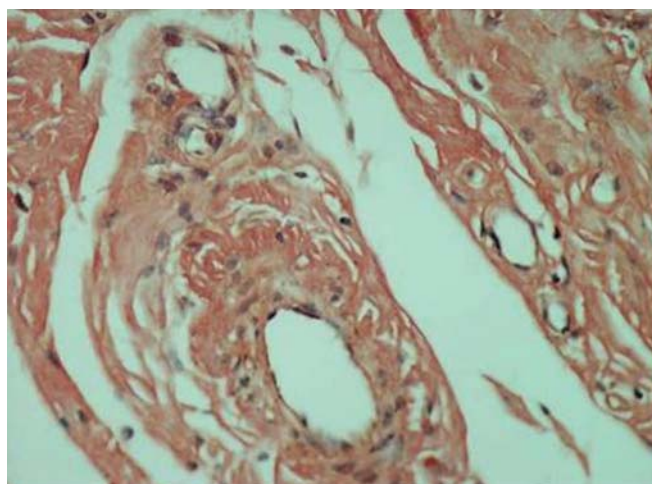 **Fig. 5:** Congo red stain showing the typical salmon pink staining of amyloid

tissue covered by hyperplastic stratified squamous epithelium. There were several thin-walled capillary sized blood vessels noted. Subepithelial stroma showed

homogenous eosinophil deposits, consistent with amyloidosis (Fig. 3). The same was confirmed by crystal violet and Congo red staining (Figs 4 and 5). The patient was treated empirically with a corticosteroid (prednisolone) and an alkylating agent (Melphalan). Although no dramatic improvement has been noticed, the patient has been put on a 1 year treatment course with regular follow-up.

DISCUSSION

Amyloidosis is a disease process resulting in the deposition and accumulation of fibrillar proteins. Even though Rokitansky first described the process in 1842, Virchow is credited with naming the substance amyloid.⁴ Grossly amyloidosis is seen as a structureless translucent material which transmits the color of the underlying tissue. Microscopically, it presents as a hyaline substance which accumulates between parenchymatous cells, staining pink with a H&E stain. Under polarized microscopy, amyloid exhibits an apple green birefringence, which is the diagnostic hallmark. On electron microscope, amyloid appears as a mass of rigid nonbranching fibrils.⁵

The symptomatology reflects organ involvement, and most patients report weakness, fatigue or weight loss.⁶ Other common presenting symptoms include ankle edema, dyspnea, paresthesias and light headedness and syncope. The most common physical findings are hepatosplenomegaly, edema, macroglossia, orthostatic hypotension and purpura. A number of associated syndromes are frequently seen, including carpal tunnel syndrome, peripheral neuropathy, nephrotic syndrome, congestive heart failure and sprue. The most significantly involved organ systems are the kidneys and heart; failure of which are the two leading causes of death.⁴ The present patient gave a history of weight loss, fatigue and ankle edema since 2 months, which was probably due to hypoproteinemia. Though pathognomonic for amyloidosis, other differentials that must be considered for macroglossia are tuberculosis, lymphangioma, hypothyroidism, acromegaly, giant cell arteritis, idiopathic muscular hypertrophy and Beckwith-Wiedemann syndrome.^{6,7}

Amyloidosis of the tongue typically results in macroglossia, manifested by increased tongue volume, tongue protrusion beyond the alveolar ridge, speech impairment, drooling and dysphagia. Significant symptoms of sleep apnea and respiratory distress may also be present.⁸ Yellow nodules and raised white lesions occurring predominately along the lateral border are also common. There may be hemorrhagic bullae present, which may rupture and ulcerate on mild trauma or with mastication.^{6,7} Enlargement and infiltration of the submandibular glands

occurs in 10% of oral cavity cases. Our patient had an increase in tongue volume and speech impairment. There was a cystic swelling in the left lateral border of the tongue, and a right submandibular gland was palpable in our patient. Radiologically, macroglossia is said to be present if the tongue is wider than 50 mm and each genioglossus muscle is wider than 11 mm.⁹ Treatment with cyclic oral steroids (prednisolone) and alkylating agents (Melphalan) can decrease the plasma cell burden but complete hematologic remission is rare.³

Surgical reduction of the tongue has been suggested in cases of amyloid macroglossia, although surgical intervention is performed only in extreme cases of macroglossia. However, complications like bleeding, difficult primary closure and wound breakdown must be borne in mind. If simply observed, they will have a slowly progressive growth pattern with an associated increase in morbidity.⁶ In our case, surgery was not done due to the morbidity associated with the procedure and lack of consensus in literature regarding the benefits of surgery.

CONCLUSION

Amyloid involvement of the tongue is almost always secondary to systemic disease. An extensive workup to differentiate systemic and localized amyloidosis is required to treat the underlying inflammatory or infectious disease. Current therapies involving alkylating agents and steroids have poor response rates though some encouraging results have been reported.¹⁰ The effect of treatment is difficult to estimate, and further research needs to be focused on this aspect.

REFERENCES

1. Kyle RA, Linos A, Beard CM, Linke RP, Gertz MA, O'Fallon WM, et al. Incidence and natural history of primary systemic amyloidosis in Olmsted County, Minnesota, 1950 through 1989. *Blood* 1992;79:1817-22.
2. Xavier SD, Bussoloti IF, Müller H. Macroglossia secondary to systemic amyloidosis: Case report and literature review. *Ear Nose Throat J* 2005;84(6):358-61.
3. Shawn D. Degenerative idiopathic and connective tissue diseases. In: Byron BJ, Jonas JT (Eds). *Head and neck surgery otolaryngology* (4th ed). Philadelphia: Lippincott Williams & Wilkins 2006:192-93.
4. Schroeder W, Gnepp DR. Pathology quiz case 2. Amyloidosis. *Arch Otolaryngol Head Neck Surg* 1987;113(8):888-91.
5. Cardwell EP, Bernhard WG, Aquino J. Amyloidosis. Report of an unusual case. *AMA Arch Otolaryngol* 1955;62(5):528-31.
6. Fahrner KS, Black CC, Gosselin BJ. Localized amyloidosis of the tongue: A Review. *Am J Otolaryngol* 2004;25(3):186-89.
7. Mazzara CA, Jahn AF, Mirani N. Pathology quiz case 2. Pathologic diagnosis: Amyloidosis of the tongue. *Arch Otolaryngol Head Neck Surg* 1992;118(4):440-43.

8. Ceber M. A new reduction glossoplasty technique for macroglossia. *Acta Otolaryngol* 2007;127:558-60.
9. Sven GL, Lars B, Westermark P. Computed tomography of the tongue in primary amyloidosis. *J Comput Assist Tomogr* 1986;10(5):836-40.
10. Kyle RA, Wagoner RD, Holley KE. Primary systemic amyloidosis: Resolution of the nephritic syndrome with melphalan and prednisolone. *Arch Intern Med* 1982;142:1445-47.

ABOUT THE AUTHORS

Hemanth Vamanshankar (Corresponding Author)

Resident, Department of Otorhinolaryngology, Head and Neck Surgery, St John's Medical College and Hospital, Bengaluru Karnataka, India, e-mail: vhemanth2000@yahoo.com

Arun B Nair

Registrar, Department of Otorhinolaryngology, Head and Neck Surgery, St John's Medical College and Hospital, Bengaluru Karnataka, India

Marjorie Correa

Professor, Department of Pathology, St John's Medical College and Hospital, Bengaluru, Karnataka, India

Ravi C Nayar

Professor, Department of Otorhinolaryngology, Head and Neck Surgery, St John's Medical College and Hospital, Bengaluru Karnataka, India